



Fig 1

Non-responding wounds



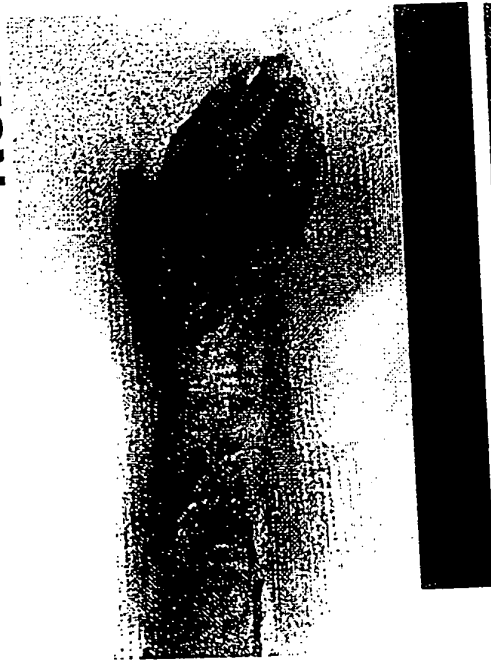

FIG 2

FIG 3

FIG 4



FIG 5



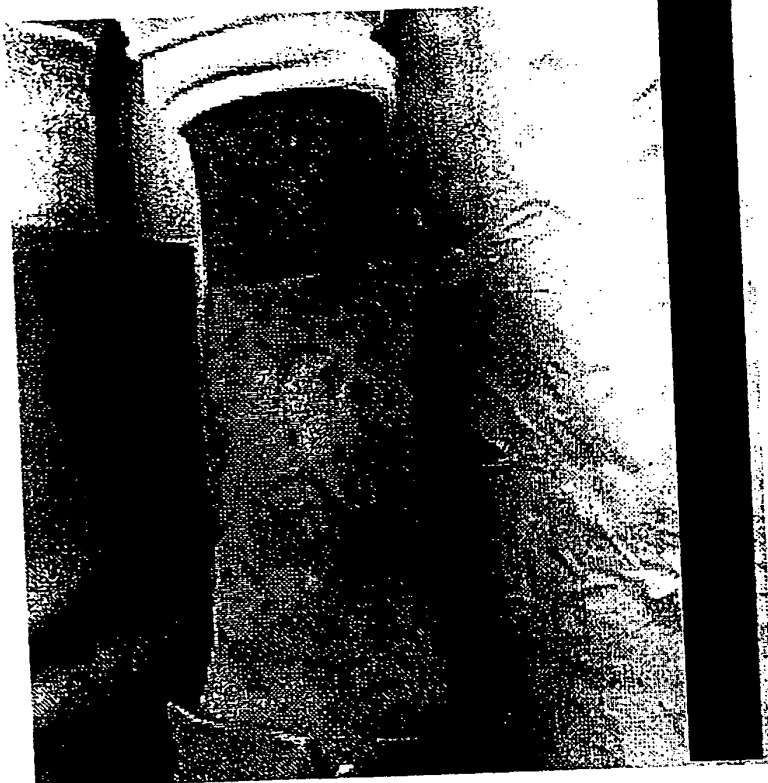

FIG 7

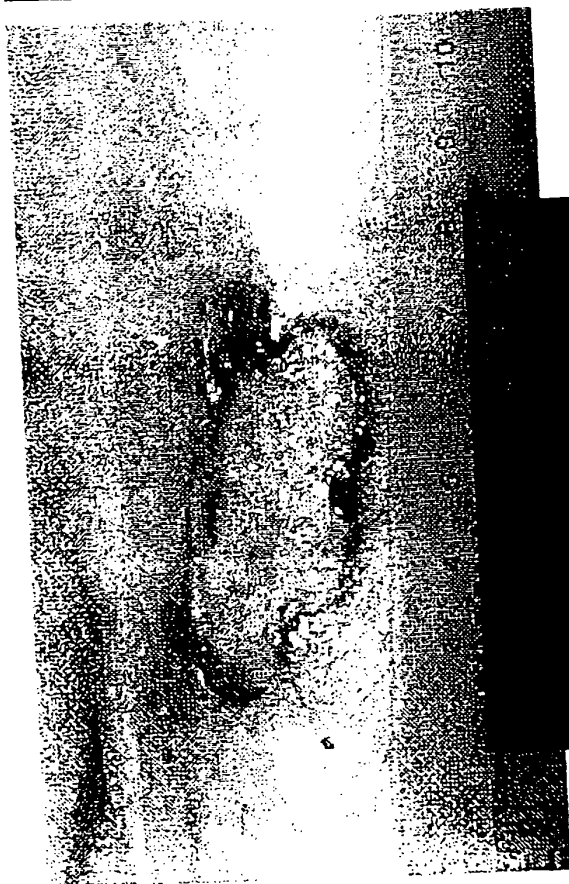

FIG 6

FIG 8

Top end consists of a broad fibrin layer with necrotic cellular debris (A)

Adjacent there is a rather broad zone with breakdown of matured collagen and inflammation (B)

Toward the bottom the inflammation declines (C)

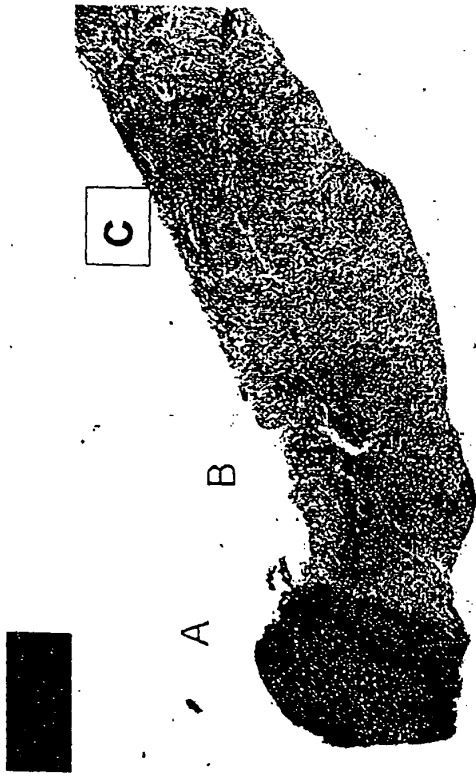

FIG 9

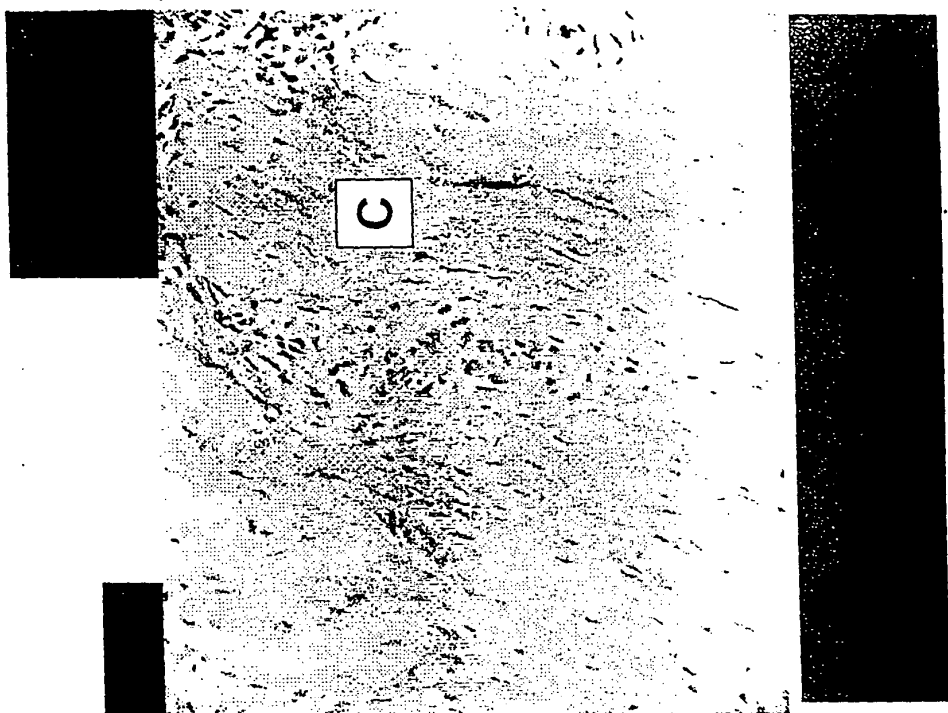

Fig 11

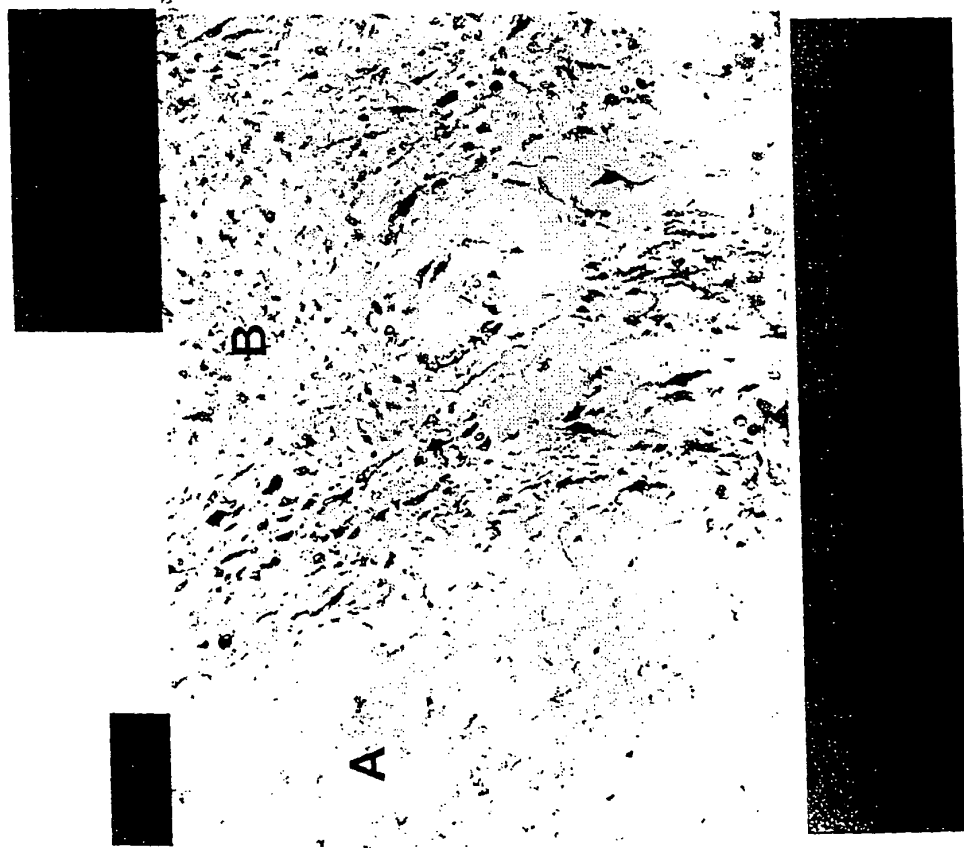

Fig 10

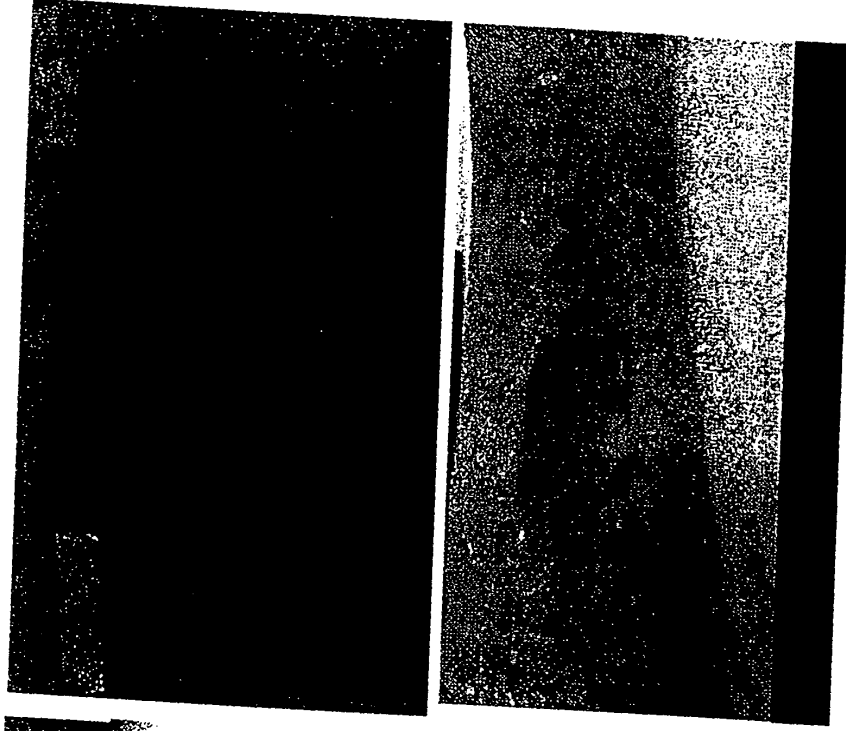

Fig 13

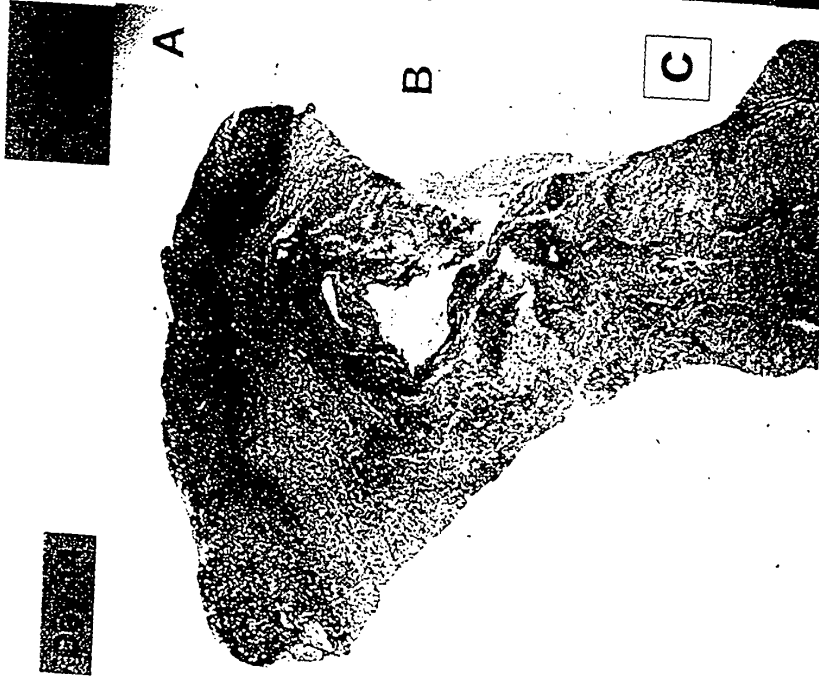

Fig 12

Fig 14



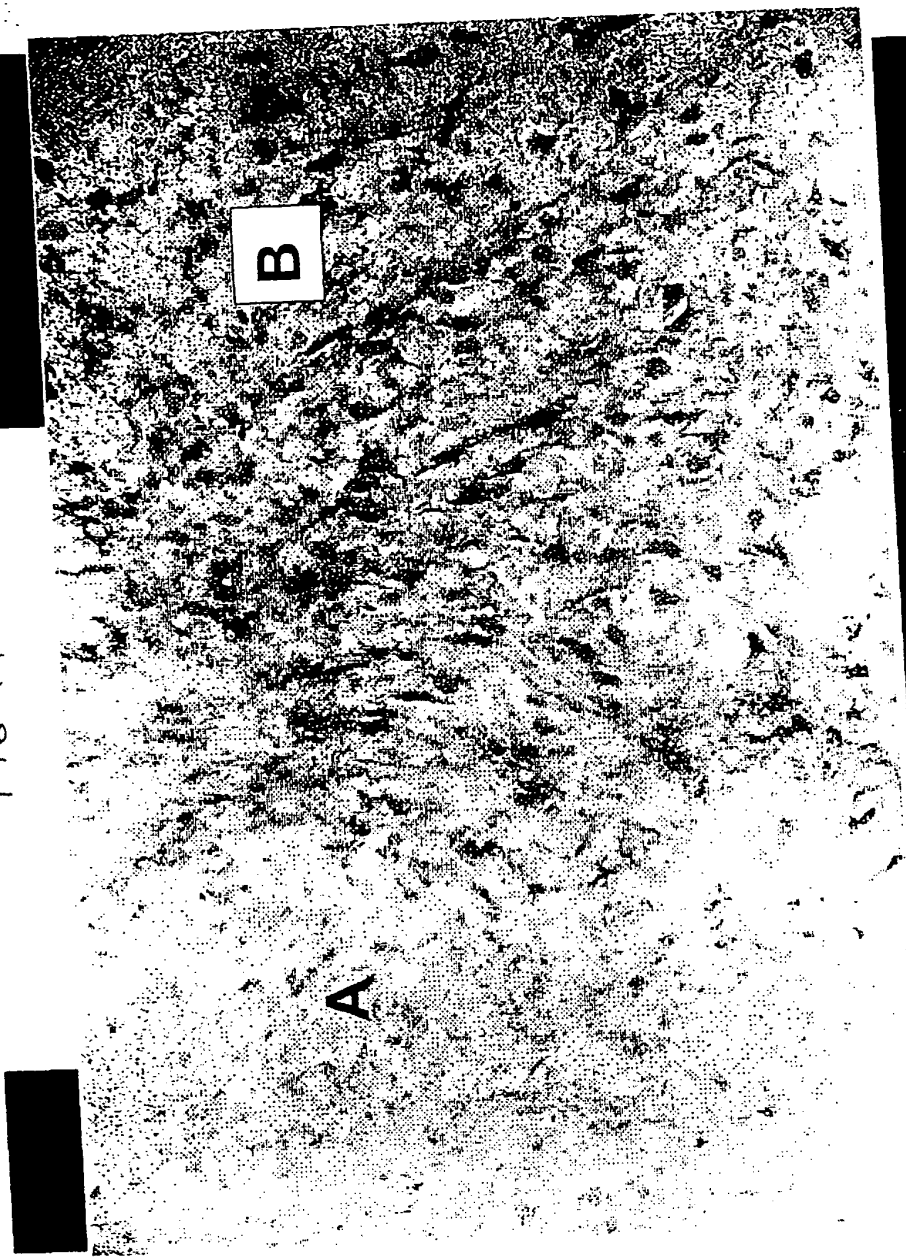

16

Fig 15

Fig 16

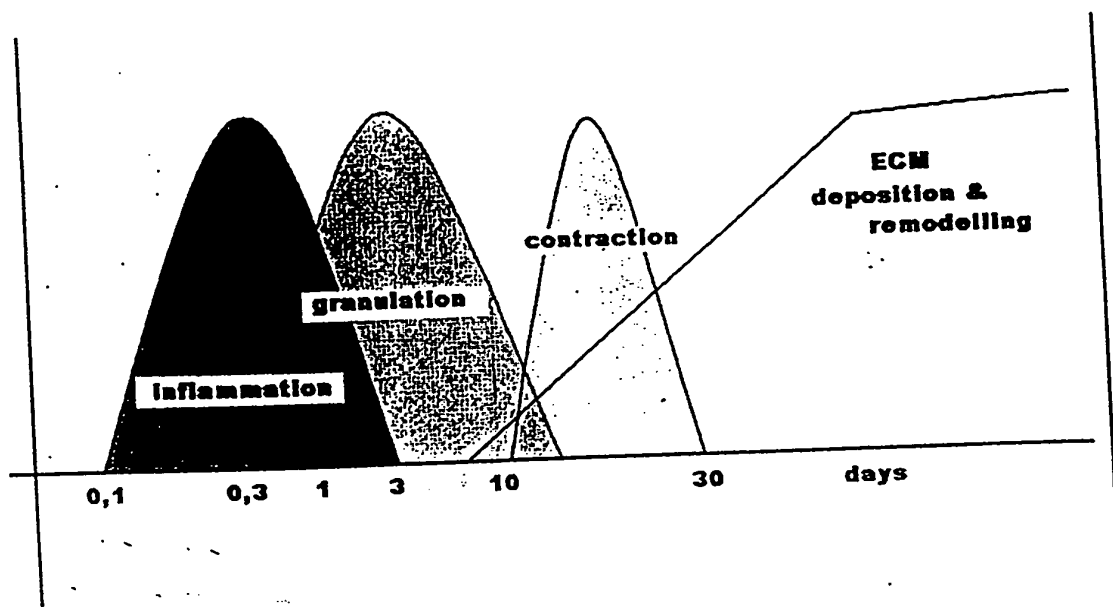

FIG 17

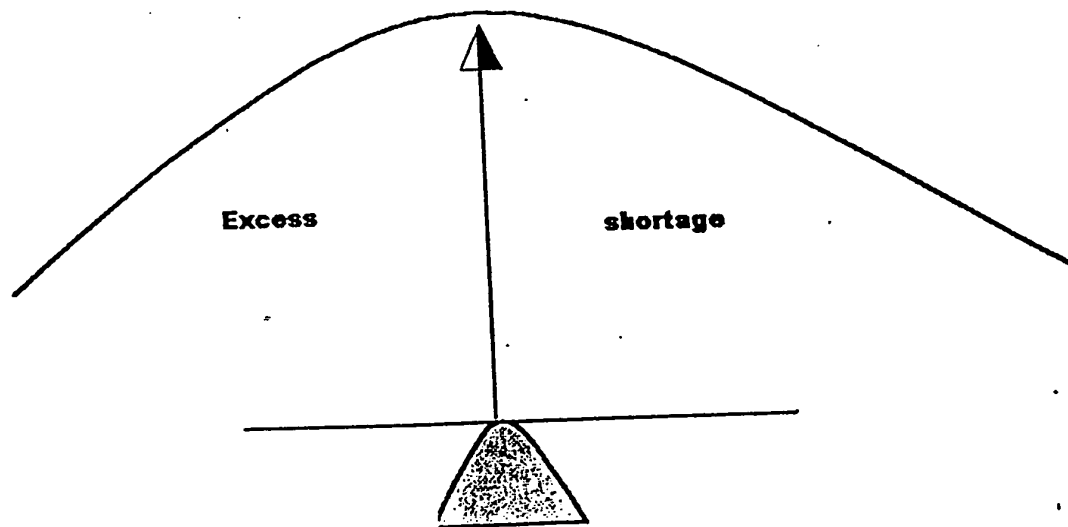

FIG 18

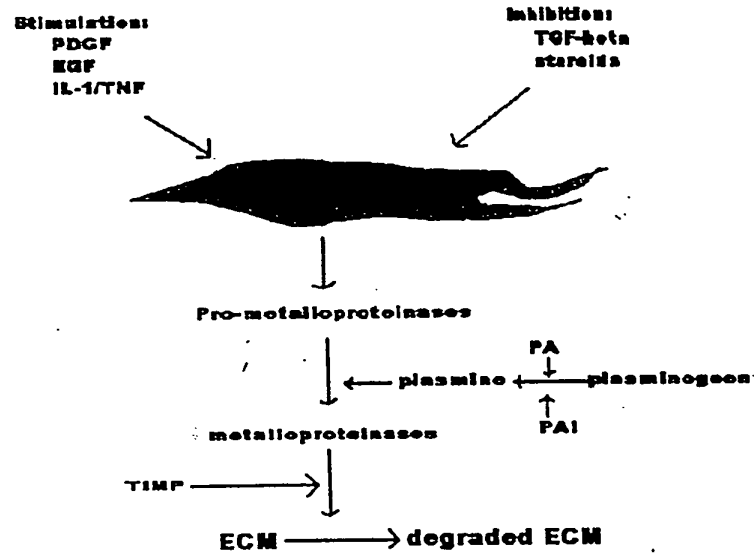

Fig 19

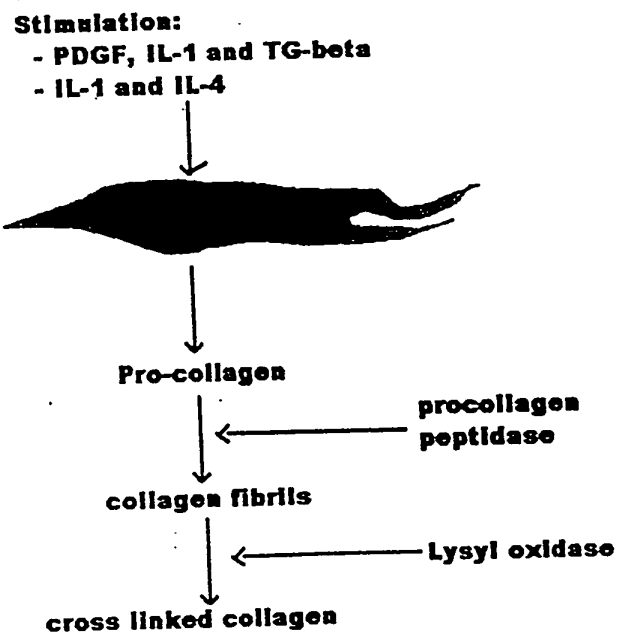

Fig 20